The role of dental care providers in the management of patients prescribed bisphosphonates: brief clinical guidance

Hassan H. Abed, BDS, MSc = Elham N. Al-Sahafi, BDS, MSc, MPhil

Dental care providers are likely to see patients who take bisphosphonates for various medical conditions, including osteoporosis, bony metastatic tumors, multiple myeloma, breast cancer, and prostate cancer. Bisphosphonates accumulate in areas of high bone turnover, leading to suppression of bone turnover and the aging of keratocytes. These adverse effects predispose the maxillary and mandibular bone to development of medication-related osteonecrosis of the jaw (MRONJ), specifically among oncology patients treated with intravenous bisphosphonate therapy. Studies have shown that stopping bisphosphonate therapy, temporarily (drug holiday) or permanently, is not significantly effective. The effectiveness of a drug holiday is likely limited due to the pharmacologic activity of bisphosphonates and their persistent, long-term effect on bone. Therefore, patients should not be discouraged from taking bisphosphonates for an existing medical condition. A dental health assessment by an oral surgeon, a dental specialist, or a well-trained general dental practitioner is highly recommended prior to treatment with bisphosphonate. The evaluating clinician must attempt to eliminate or mitigate risk factors to prevent the development of MRONJ. It is crucial for dental care providers to recognize the clinical signs and symptoms of MRONJ, including its radiographic appearance. In cases of any suspicious oral lesion, early referral to an oral surgeon is crucial. It is better to avoid dental extractions during the active period of treatment and to treat the tooth carefully with nonsurgical root canal treatment instead. This review provides brief clinical guidance for dental care providers regarding management of patients prescribed bisphosphonates and ways to help minimize patients' risk of developing MRONJ.

Received: August 25, 2016 Revised: October 28, 2016 Accepted: November 17, 2016

Key words: dental extractions, dental oncology, medication-related osteonecrosis of the jaw, MRONJ, nonsurgical root canal treatment



Exercise No. 420, p. 25 Subject code: Special Patient Care (750) By isphosphonates are one of the most widely used bone-modifying agents.¹ They are a nonmetabolized analog of pyrophosphate, consisting of 2 groups of phosphate with 2 chains (designated R_1 and R_2) bound together by a carbon atom.^{2,3} There are 2 classes of bisphosphonates, defined by the presence or absence of a nitrogen atom, that have different modes of action.^{4,5} For example, the nitrogen group is extremely bone selective and has a high affinity for calcium ions.^{6,7} Therefore, it is attracted strongly to the bone.

During the bone resorption process, bisphosphonate is released from the bone surface, where it is taken up by osteoclasts.⁸ This inhibits farnesyl pyrophosphate synthase and targets protein prenylation (reversed by a substrate for protein prenylation, geranylgeraniol), leading to reduction of the function and activity of osteoclasts, thus enhancing their apoptosis and stimulating osteoclast inhibitor factors, which in turn induce the downregulation of matrix metalloproteases and bone formation.^{1,7-9}

Unfortunately, bisphosphonates accumulate in areas of high bone turnover—such as the mandible and maxilla—leading to suppression of bone turnover and the aging of keratocytes, resulting in defective reepithelization in the oral cavity and delayed wound healing.^{5,10,11} Bisphosphonates also have antiangiogenesis effects, reducing the blood supply to tissues (Chart).¹² These unwanted effects predispose the maxillary and mandibular bone to development of medication-related osteonecrosis of the jaw (MRONJ). MRONJ is defined as an unhealed, exposed area of bone that is present for more than 8 weeks in a nonirradiated maxilla or mandible of a patient treated with bisphosphonates and/or certain other antiresorptive (denosumab) and antiangiogenic therapies.^{13,14} The conventional appearance of MRONJ on a periapical dental radiograph is a thickening of the lamina dura, moderate bony sclerosis, and osteolysis in the socket, which might extend into the inferior alveolar nerve canal, causing a narrowing of the canal and resulting in painful neuropathy (Figure).¹⁵⁻¹⁷

The original term used to describe this condition was *bisphosphonate-related osteonecrosis of the jaw* (BRONJ), but it recently has been replaced with the broader term *MRONJ*, as other forms of antiresorptive therapy in addition to bisphosphonates have been found to cause osteonecrosis involving the mandible and maxilla.^{18,19} The term *MRONJ* will be used in the present review, which provides brief clinical guidance for dental care providers regarding management of patients prescribed bisphosphonates and ways to help minimize patients' risk of developing MRONJ.

Published with permission of the Academy of General Dentistry. © Copyright 2018 by the Academy of General Dentistry. All rights reserved. For printed and electronic reprints of this article for distribution, please contact jkaletha@mossbergco.com. **Chart.** Pathophysiology of medication-related osteonecrosis of the jaw.

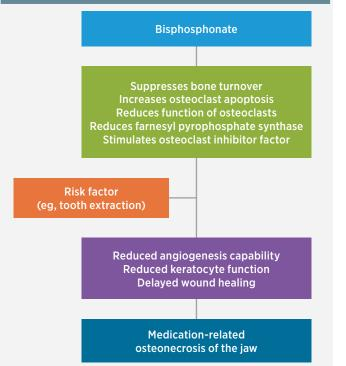

Medical conditions treated with bisphosphonates

Use of bisphosphonates can help to prevent bone resorption and fracture, reducing the risk of morbidity and mortality.² Bisphosphonates are used to treat women with postmenopausal osteoporosis.²⁰ They are also used in the treatment of other nonmalignant medical conditions, such as osteogenesis imperfecta, fibrous dysplasia, Paget disease, and primary hyperparathyroidism.²⁰⁻²⁵

Bisphosphonates are also prescribed for treatment of several malignant conditions, including bone tumors associated with metastatic cancer, hypercalcemia of malignancy, multiple myeloma, and bone cancers such as Ewing sarcoma (the second most common bone cancer in young adolescents).^{2,26-29} Additionally, as they have an antitumor effect, bisphosphonates can be used in the treatment of breast and prostate cancers.³⁰⁻³²

Incidence and prevalence of MRONJ

The exact incidence of MRONJ is still unknown.³³ However, studies have shown that the risk of developing MRONJ in patients prescribed an oral bisphosphonate differs substantially from the risk in patients prescribed intravenous therapy.³³⁻³⁶ Furthermore, the incidence of MRONJ differs depending on the reason the patient takes the drug; underlying medical conditions; and duration of exposure to the drug. For instance, some medical reports have estimated the incidence of MRONJ to be 1% (1 case per 100) in cancer patients treated with antiresorptive or antiangiogenic drugs and 0.01%-0.10% (1-10 cases per

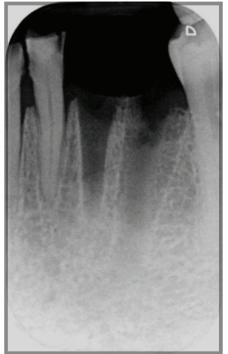

Figure. Conventional periapical dental radiographic appearance of medication-related osteonecrosis of the jaw for a patient treated with intravenous bisphosphonate. Note the thickening of the lamina dura, moderate bony sclerosis, and osteolysis in the socket.

10,000) in osteoporosis patients treated with antiresorptive drugs. $^{\scriptscriptstyle 35}$

In their systematic review, Khan et al found the greatest incidence of osteonecrosis of the jaw (1%-15%) among oncology patients, who receive these medications in high doses at frequent intervals.³⁶ They estimated the incidence of osteonecrosis of the jaw among osteoporosis patients to be 0.001%-0.01%, a rate only slightly higher than the reported incidence among the general population (less than 0.001%).³⁶

Lo et al found obvious differences in the prevalence of MRONJ in different areas of the world.³⁷ They discovered that the prevalence of MRONJ in the United States was 1 in 1537 of the entire cohort study (8572 patients received oral bisphosphonates), which represents 28/100,000 per personyears of exposure.³⁷ Conversely, a retrospective study in Saudi Arabia reported no cases of MRONJ in 88 patients undergoing bisphosphonate therapy (79 patients [89.8%] received oral bisphosphonates and 9 patients [10.2%] received intravenous bisphosphonates).³⁸ A 3-year, international, multicenter, randomized, double-blind, placebo-controlled clinical trial study of 7714 patients with postmenopausal osteoporosis (3862 patients in the zoledronic acid group and 3852 patients in the placebo group) reported only 2 MRONJ cases (1 participant in each group).³⁹ Furthermore, a Swedish retrospective study of 64 patients with osteogenesis imperfecta who received monthly intravenous infusion of bisphosphonates did not report any MRONJ cases.⁴⁰ In the United Kingdom, a study recording new cases of avascular necrosis of the jaws

Table 1. Reported use of bisphosphonates and development of MRONJ in patients with different medical conditions.

Study		Patients		Bisphosphonate therapy			Cases of
Author (year)	Туре	No.	Age (y)	Reasons	Route	Duration (y)	MRONJ
Alzoman (2011) ³⁸	Retrospective cohort	88	30-80	Bone diseases in 76 patients; cancer in 8 patients; unreported in 4 patients	79 Oral 9 IV	1.0-9.0	No cases reported
Lo et al (2010) ³⁷	Retrospective cohort	8572	76-82	Any medical condition except dementia or HIV; patients taking IV bisphosphonates were excluded	Oral	2.5-4.7	9
Walter et al (2009) ⁵⁵	Retrospective cohort	75	30-92	Metastatic breast cancer	Oral or IV every 3 or 4 wk	6.0-9.3	4
Vahtsevanos et al (2009) ²⁸	Longitudinal cohort	1621	41-92	Multiple myeloma, breast cancer, or prostate cancer	IV	> 0.5	80
Grbic et al (2008) ³⁹	3-Year, international, multicenter, randomized, double-blind, placebo- controlled clinical trial	7714 (3862 in zoledronic acid group and 3852 in placebo group)	65-89	Postmenopausal osteoporosis	IV	3.0	2 (1 in eac group)
Malmgren et al (2008) ⁴⁰	Retrospective cohort	64	0.25-20.90	Osteogenesis imperfecta	Monthly IV infusion for all 64 patients; 10 continued with oral therapy	0.5-12.5	No cases reported

over a 2-year period documented 369 cases of MRONJ.⁴¹ The authors reported:

A total of 383 cases [of avascular necrosis of the jaws] were registered: 369 were described as BRONJ, 5 as avascular necrosis, and 9 were unknown. Bisphosphonates had been given orally in 207 (56%), intravenously in 125 (34%), both orally and intravenously in 27 (7%), and was unknown in 9 (2%); one had been given denosumab.⁴¹

Risk factors and prevention

The differences in reported incidence rates may reflect the unclear clinical guidance on preventing the development of MRONJ. Current guidance is mainly based on expert opinions as well as case and clinical series reports. A randomized, controlled, prospective experimental study recommended that bisphosphonate therapy be stopped temporarily or permanently at the time of a dental procedure to help reduce the risk of developing MRONJ.⁴² However, another study has shown that there was no statistically significant difference in the development of MRONJ when a patient submits to a preoperative drug holiday.⁴³ Additionally, a drug holiday is not justified in patients who are at risk for spinal fracture.⁴⁴ For osteoporosis patients who are at risk of fracture, the benefits of continuing the drug outweigh the risk of rare adverse events in the early phases of bisphosphonate therapy.⁴⁵ Therefore, a drug holiday is still considered to be controversial, as randomized clinical trial studies based on risk and benefit assessments are not yet available for the selection of candidates.⁴⁶ If a drug holiday is considered, its duration and length should be individualized for each patient based on fracture history and the patient's other underlying medical conditions; it should not be standard for every patient.45,47

Table 2. Staging and treatment strategies for medication-related osteonecrosis of the jaws suggested by the American Association of Oral and Maxillofacial Surgeons.^{13,14}

Stage	Oral manifestations	Recommendations		
0	 Unexposed necrotic bone with nonspecific symptoms such as odontalgia, jaw pain, sinusitis, and neurosensory dysfunction Clinical investigation showing loosening of teeth with periapical pathosis not related to odontogenic infection Radiographic appearance of bone loss, change of trabecular pattern, osteosclerosis, and thickening of the lamina dura 	 Systemic approaches, including prescribed analgesics for chronic pain and antimicrobial medications to control infection Close follow-up to detect progression to a higher stage of disease Patient education about the possible risk factors 		
1	 Asymptomatic exposed necrotic bone with no evidence of infection Radiographic appearance similar to the findings in stage 0 	 Antimicrobial mouthrinse Close monitoring every 3 months Patient education about the possible risk factors 		
2	 Symptomatic, exposed necrotic bone; pain and redness in the affected region; and evidence of infection, with or without purulent discharge 	 Systemic antibiotics, antimicrobial mouthrinse, and analgesics Debridement and gentle irrigation to help reduce infection and irritation 		
3	 Findings similar to those in stage 2 but extending to the inferior border of the mandible, maxillary sinus, and zygoma Pathologic fracture and extraoral fistula 	 Conservative approaches with antimicrobial medication and analgesics Antimicrobial mouthrinse Surgical debridement or resection 		

General recommendations:

• An oral surgeon should be consulted at all stages.

• Most microbes isolated from exposed bone are sensitive to the penicillin category of antimicrobial medications. However, for patients who are allergic to penicillin, other antimicrobial agents could be used (eg, clindamycin, metronidazole, or erythromycin).

• Microbial culture sensitivity testing is recommended.

Generally, bisphosphonates are well tolerated and rarely cause clinically significant side effects.¹¹ As noted, however, MRONJ has been reported in some patients under treatment with bisphosphonates, more specifically those treated with intravenous injections.⁴⁸⁻⁵⁰ The greater incidence associated with intravenous bisphosphonates may reflect the fact that they are taken at higher doses over shorter intervals than oral bisphosphonates.⁵¹ For example, intravenous pamidronate and/or zoledronic acid have been associated with most cases of MRONJ.^{52,53} A cohort study by Vahtsevanos et al reported the incidence of MRONJ in 1621 oncology patients who received monthly intravenous doses of bisphosphonates.²⁸ The reported incidences were 3.1%, 4.9%, and 8.5% for breast cancer, prostate cancer, and multiple myeloma, respectively. The study clearly showed that oncology patients undergoing intravenous bisphosphonates are at a high risk of developing MRONJ.²⁸ In contrast, some researchers consider the association between oral bisphosphonates and osteonecrosis of the jaw to be insignificant.⁵⁴ Table 1 shows studies investigating different medical conditions treated with bisphosphonates as well as the route and duration of administration and any associated development of MRONJ.^{28,37-40,55}

Because of the lack of consensus on risks, the guidelines for patients treated with bisphosphonates and undergoing dental

procedures (such as oral surgery or dental implant placement) are often vague and lack supporting evidence.⁵⁴ However, the rarity of these cases does not justify dental neglect of these patients, and dental care providers have to assess any patient treated with these drugs, either orally or intravenously. Table 2 shows a summary of the staging and treatment strategies for MRONJ suggested by the American Association of Oral and Maxillofacial Surgeons.^{13,14}

Some studies have identified other contributing factors that might increase the risk of developing MRONJ. As noted previously, an increased risk is particularly associated with intravenous administration of bisphosphonate.⁵⁶ Other risk factors include intraoral trauma, oral surgery, concurrent anticancer treatment, dental extractions, poorly fitted dental appliances, concurrent use of glucocorticoids (possibly resulting in corticosteroid-related osteoporosis), smoking, alcohol abuse, periodontal diseases, and dental diseases.^{12,56-62} Dental care providers must attempt to eliminate or mitigate risk factors to prevent the development of MRONJ.

Differential diagnosis

Dental care providers have to differentiate any lesion suspected of being MRONJ from other conditions, such as sinusitis, mucositis,

periapical pathosis, osteoradionecrosis, periodontitis, gingivitis, and osteomyelitis.⁶³ The patient's medical and dental histories and a preliminary clinical examination are the key factors for diagnosis of MRONJ. Once MRONJ has been identified in a patient, it is necessary to consult with an oral surgeon or refer the patient to an osteonecrosis center, if one is available, as early treatment will help to slow the progression of the disease.

Dental management of patients treated with bisphosphonate therapy Dental treatment prior to bisphosphonate therapy

Prior to starting bisphosphonate therapy, the patient should be assessed by an oral surgeon, a dental specialist, or a well-trained general dental practitioner. The clinician should strive to improve the patient's oral health by removing any foci of infection through extraction of nonrestorable or infected teeth and perform follow-up examinations to determine the success of the healing process.^{38,64} Additionally, simple restorations, scaling, polishing, and the adjustment of poorly fitting dentures should be performed before bisphosphonate therapy begins.

The dental team should always give general advice to the patient to help reduce the risk of MRONJ and prevent oral disease.³⁴ This includes advice on the patient's oral hygiene regimen, smoking cessation, and diet (especially reduction of sugar intake) and recommendations for regular dental follow-up. The dental team must discuss the signs and symptoms of MRONJ with the patient so he or she can detect the condition in the early stages and seek assistance.⁶⁵ Patients need to report newly developed oral lesions, loose teeth, swelling, pain, and chronic unhealed lesions to their general dental practitioners. The use of dental alert cards for patients at risk of MRONJ (eg, oncology patients) is recommended.⁶⁶ These cards provide valuable information immediately to any dental professional treating the patient.

Dental treatment during and after bisphosphonate therapy

Patients undergoing bisphosphonate therapy should not be subjected to any procedures that have an impact on bone, such as dental extractions, implants, complex restorations, periodontal debridement, and root surface debridement.³⁵ However, patients can undergo routine treatments, such as scaling, polishing, simple restorations, and radiographic examinations.³⁵ Additionally, it is important for the dental team to inform the patient about both the possibility and rarity of MRONJ verbally and in writing.

A recent systematic review showed that there was no scientific evidence of the efficacy of the MRONJ prevention guidelines in patients subjected to tooth extraction.⁶⁷ A laboratory-based study on mice exposed to antiresorptive medications showed that extraction of diseased teeth led to poor healing, including muco-sal defects and osteonecrosis; in contrast, when healthy teeth were extracted, mucosal healing was normal in 90% of mice.⁶⁸ The results suggest that the presence of dental disease is an important factor in the development of MRONJ. This is especially true in patients treated with intravenous bisphosphonates. In such cases, dental care providers have to assess the situation and consult with an oral surgeon about proper management of diseased teeth.

Root canal treatment has shown effective results in relieving pain and avoiding dental extractions that might precipitate MRONJ.⁶⁹⁻⁷¹ Although nonsurgical endodontic treatment appears safe, care should be taken during rubber dam and clamp adjustment.^{72,73}

As noted, the management of patients treated with bisphosphonate therapy is controversial. However, a prospective 6-year study concluded that initiation of a preventive dental care protocol prior to bisphosphonate therapy and regular follow-up dental care at 3-month intervals during therapy will significantly reduce the risk that patients will develop MRONJ.⁷⁴

Conclusion

Dental care providers have to consider the possibility that MRONJ may develop in any patients treated with bisphosphonates in the past. Additionally, dentists must carefully assess any patients who are currently prescribed bisphosphonates, particularly those treated intravenously. It is preferable if oral pathoses and dental disease can be eliminated or mitigated before bisphosphonate therapy is initiated. The inclusion of dentistry in the care pathway for these patients is the key factor to avoid possible future complications.

There is no absolute evidence to support the idea that the risk of MRONJ is reduced by stopping the medication temporarily or permanently. The effectiveness of drug holidays is likely limited due to the pharmacologic activity of bisphosphonates and their persistent, long-term effect on bone. In cases of any suspicious oral lesion, early referral to an oral surgeon is crucial. It is better to avoid dental extractions during the active period of treatment and to treat the tooth carefully with nonsurgical root canal treatment instead.

There is a substantial lack of evidence and consistency in the reported incidences of MRONJ in different countries. The reported incidences of MRONJ should be interpreted with caution based on each country's guidelines, if they are available. Further clinical trials in conjunction with regular follow-up examinations are required to determine the factors involved in the development of MRONJ and their relative importance, which will help in the establishment of consistent preventive guidelines.

Author information

Dr Abed is a special care dentist, Department of Sedation and Special Care Dentistry, Guy's Hospital, King's College London, England, where Dr Al-Sahafi is a dentist and oral biologist, Department of Mucosal and Salivary Biology, Unit of Head and Neck Oncology.

References

- Baron R, Ferrari S, Russell RG. Denosumab and bisphosphonates: different mechanisms of action and effects. *Bone*. 2011;48(4):677-692.
- Gavaldá C, Bagán JV. Concept, diagnosis and classification of bisphosphonate-associated osteonecrosis of the jaws. A review of the literature. *Med Oral Patol Oral Cir Bucal*. 2016;21 (3):e260-e270.
- Dunford JE, Kwaasi AA, Rogers MJ, et al. Structure-activity relationships among the nitrogen containing bisphosphonates in clinical use and other analogues: time-dependent inhibition of human farnesyl pyrophosphate synthase. J Med Chem. 2008;51(7):2187-2195.
- 4. Russell RG. Bisphosphonates: from bench to bedside. Ann NY Acad Sci. 2006;1068:367-401.
- Beninati F, Pruneti R, Ficarra G. Bisphosphonate-related osteonecrosis of the jaws (BRONJ). Med Oral Patol Oral Cir Bucal. 2013;18(5):e752-e758.

- Russell RG. Bisphosphonates: mode of action and pharmacology. *Pediatrics*. 2007;119 (Suppl 2):S150-S162.
- Russell RG, Xia Z, Dunford JE, et al. An update on mechanisms of action and how these relate to clinical efficacy. Ann N Y Acad Sci. 2007;1117:209-257.
- Hokugo A, Christensen R, Chung EM, et al. Increased prevalence of bisphosphonate-related osteonecrosis of the jaw with vitamin D deficiency in rats. *J Bone Miner Res.* 2010;25(6): 1337-1349.
- Marx RE, Sawatari Y, Fortin M, Broumand V. Bisphosphonate-induced exposed bone (osteonecrosis/osteopetrosis) of the jaws: risk factors, recognition, prevention, and treatment. *J Oral Maxillofac Surg.* 2005;63(11):1567-1575.
- Allen MR, Burr DB. Mandible matrix necrosis in beagle dogs after 3 years of daily oral bisphosphonate treatment. J Oral Maxillofac Surg. 2008;66(5):987-994.
- Tambuwala A, Kaul D, Vyawahare A. Bisphosphonate related osteonecrosis of jaws: a case report and literature review. *Guident*. 2015;8(3):48-52. http://www.guident.net/articles/ oral-surgery/bisphosphonate-related-osteonecrosis-of-jaws-a-case-report-and-literaturereview.html.
- Allen MR, Burr DB. The pathogenesis of bisphosphonate-related osteonecrosis of the jaw: so many hypotheses, so few data. J Oral Maxillofac Surg. 2009;67(5 Suppl):61-70.
- 13. Advisory Task Force on Bisphosphonate-Related Osteonecrosis of the Jaws, American Association of Oral and Maxillofacial Surgeons. American Association of Oral and Maxillofacial Surgeons position paper on bisphosphonate-related osteonecrosis of the jaws. J Oral Maxillofac Surg. 2007;65(3):369-376.
- Ruggiero SL, Dodson TB, Fantasia J, et al. American Association of Oral and Maxillofacial Surgeons position paper on medication-related osteonecrosis of the jaw–2014 update. J Oral Maxillofac Surg. 2014;72(10):1938-1956 [errata: 2015;73(9):1979 and 2015;73(7):1440].
- Arce K, Assael LA, Weissman JL, Markiewicz MR. Imaging findings in bisphosphonate-related osteonecrosis of jaws. J Oral Maxillofac Surg. 2009;67(5):75-84.
- Zadik Y, Benoliel R, Fleissig Y, Casap N. Painful trigeminal neuropathy induced by oral bisphosphonate-related osteonecrosis of the jaw: a new etiology for the numb-chin syndrome. *Quintessence Int.* 2012;43(2):97-104.
- Sierra-Hidalgo F, de Pablo-Fernández E, Correas-Callero E, Villarejo-Galende A. Numb chin syndrome caused by biphosphonates-induced osteonecrosis of the jaw [in Spanish]. *Rev Neurol.* 2009;49(4):190-192.
- Yamachika E, Matsubara M, Ikeda A, Matsumura T, Moritani N, Iida S. Treatment of osteonecrosis of the jaw. J Craniofac Surg. 2015;26(7):e575-e577.
- Turner B, Drudge-Coates L, Ali S, et al. Osteonecrosis of the jaw in patients receiving bonetargeted therapies: an overview-Part I. Urol Nurs. 2016;36(3):111-116, 154.
- Holder KK, Kerley SS. Alendronate for fracture prevention in postmenopause. Am Fam Physician. 2008;78(5):579-581.
- Apolinário AC, Sindeaux R, de Souza Figueiredo PT, et al. Dental panoramic indices and fractal dimension measurements in osteogenesis imperfecta children under pamidronate treatment. *Dentomaxillofac Radiol*. 2016;45(4):20150400.
- 22. Seehra J, Sloan P, Oliver RJ. Paget's disease of bone and osteonecrosis. *Dent Update*. 2009;36(3):166-8, 171-172.
- Baykan EK, Saygılı LF, Erdogan M, Cetinkalp S, Ozgen AG, Yilmaz C. Efficacy of zoledronic acid treatment in Paget disease of bone. *Osteoporos Int*. 2014;25(9):2221-2223.
- Kinoshita Y. Endocrine disorders and osteoporosis [in Japanese]. Nihon Rinsho. 2015;73(10): 1728-1732.
- Köhler B, Philippe J. News in endocrinology: management of asymptomatic primary hyperparathyroidism in 2014 [in French]. *Rev Med Suisse*. 2015;11(456-457):58-61.
- Smith A, Kressley A, Saif MW. Oral osteonecrosis associated with the use of zoledronic acid: first case of a patient with advanced pancreatic cancer and bone metastases. *JOP*. 2009;10 (2):212-214.
- Tagiyev A, Demirbilek H, Tavil B, Buyukyilmaz G, Gumruk F, Cetin M. Severe hypercalcemia in a child with acute lymphoblastic leukemia relapse: successful management with combination of calcitonin and bisphosphonate. J Pediatr Hematol Oncol. 2016;38(3):232-234.
- Vahtsevanos K, Kyrgidis A, Verrou E, et al. Longitudinal cohort study of risk factors in cancer patients of bisphosphonate-related osteonecrosis of the jaw. J Clin Oncol. 2009;27(32):5356-5362.
- Odri G, Kim PP, Lamoureux F, et al. Zoledronic acid inhibits pulmonary metastasis dissemination in a preclinical model of Ewing's sarcoma via inhibition of cell migration. *BMC Cancer*. 2014;14:169.
- Jiang P, Zhang P, Mukthavaram R, et al. Anti-cancer effects of nitrogen-containing bisphosphonates on human cancer cells. *Oncotarget*. 2016;7(36):57932-57942.
- Wadhwa VK, Weston R, Parr NJ. Frequency of zoledronic acid to prevent further bone loss in osteoporotic patients undergoing androgen deprivation therapy for prostate cancer. *BJU Int.* 2010;105(8):1082-1088.
- Scher HI. Defining new standards of care for men with prostate cancer. Lancet. 2016;387 (10024):1135-1137.
- Masoodi NA. Oral bisphosphonates and the risk for osteonecrosis of the jaw. Br J Med Pract. 2009;2(2):11-15.

- Brock G, Barker K, Butterworth CJ, Rogers S. Practical considerations for treatment of patients taking bisphosphonate medications: an update. *Dent Update*. 2011;38(5):313-314, 317-318, passim.
- 35. Scottish Dental Clinical Effectiveness Program. Oral Health Management of Patients at Risk of Medication-related Osteonecrosis of the Jaw: Dental Clinical Guidance. March 1, 2017. http://www.sdcep.org.uk/published-guidance/medication-related-osteonecrosis-of-thejaw/. Accessed January 30, 2018.
- Khan AA, Morrison A, Hanley DA, et al. Diagnosis and management of osteonecrosis of the jaw: a systematic review and international consensus. J Bone Miner Res. 2015;30(1):3-23.
- Lo JC, O'Ryan FS, Gordon NP, et al. Prevalence of osteonecrosis of the jaw in patients with oral bisphosphonate exposure. J Oral Maxillofac Surg. 2010;68(2):243-253.
- **38.** Alzoman HA. Prevalence of jaw osteonecrosis among patients receiving bisphosphonates in Riyadh. *King Saud Univ J Dent Sci.* 2011;2(1-2):29-32.
- 39. Grbic JT, Landesberg R, Lin SQ, et al. Incidence of osteonecrosis of the jaw in women with postmenopausal osteoporosis in the health outcomes and reduced incidence with zoledronic acid once yearly pivotal fracture trial. J Am Dent Assoc. 2008;139(1):32-40.
- Malmgren B, Åström E, Söderhäll S. No osteonecrosis in jaws of young patients with osteogenesis imperfecta treated with bisphosphonates. J Oral Pathol Med. 2008;37(4):196-200.
- Rogers SN, Palmer NOA, Lowe D, Randall C. United Kingdom nationwide study of avascular necrosis of the jaws including bisphosphonate-related necrosis. *Br J Oral Maxillofac Surg.* 2015;53(2):176-182.
- 42. Zandi M, Dehghan A, Ghadermazi K, Malekzadeh H, Akbarzadeh M. Perioperative discontinuation of intravenous bisphosphonate therapy reduces the incidence and severity of bisphosphonate-related osteonecrosis of the jaw: a randomized, controlled, prospective experimental study in rats. J Craniomaxillofac Surg. 2015;43(9):1823-1828.
- 43. Park JC, Rhee SH, Kim YH, et al. The effectiveness of the surgical approach and drug-holiday on the treatment of bisphosphonate related osteonecrosis of the jaw patient. Int J Oral Maxillofac Surg. 2015;44(Suppl 1):e275.
- McClung M, Harris ST, Miller PD, et al. Bisphosphonate therapy for osteoporosis: benefits, risks, and drug holiday. *Am J Med*. 2013;126(1):13-20.
- Silverman SL, Adachi JD, Dennison E, International Osteoporosis Foundation Epidemiology/ Quality of Life Working Group. Bisphosphonate drug holidays: we reap what we sow. Osteoporos Int. 2016;27(3):849-852.
- 46. Lee SH, Gong HS, Kim TH, et al. Position statement: drug holiday in osteoporosis treatment with bisphosphonates in South Korea. J Bone Metab. 2015;22(4):167-174.
- Villa JC, Gianakos A, Lane JM. Bisphosphonate treatment in osteoporosis: optimal duration of therapy and the incorporation of a drug holiday. HSS J. 2016;12(1)66-73.
- Hong JW, Nam W, Cha IH, et al. Oral bisphosphonate-related osteonecrosis of the jaw: the first report in Asia. Osteoporos Int. 2010;21(5):847-853.
- Kicken M, Van Cann EM, Koole R. Bisphosphonate-associated osteonecrosis of the jaws. 2. Six case reports [in Dutch]. Ned Tijdschr Tandheelkd. 2007;114(10):428-431.
- Hoff AO, Toth BB, Altundag K, et al. Osteonecrosis of the jaw in patients receiving intravenous bisphosphonate therapy. J Clin Oncol. 2006;24(18 Suppl):8528.
- Thumbigere-Math V, Sabino MC, Gopalakrishnan R, et al. Bisphosphonate-related osteonecrosis of the jaw: clinical features, risk factors, management, and treatment outcomes of 26 patients. J Oral Maxillofac Surg. 2009;67(9):1904-1913.
- Migliorati CA, Siegel MA, Elting LS. Bisphosphonate-associated osteonecrosis: a long-term complication of bisphosphonate treatment. *Lancet Oncol.* 2006;7(6):508-514.
- 53. Jarnbring F, Kashani A, Björk A, et al. Role of intravenous dosage regimens of bisphosphonates in relation to other aetiological factors in the development of osteonecrosis of the jaws in patients with myeloma. Br J Oral Maxillofac Surg. 2015;53(10):1007-1011.
- Otto S, Abu-Id MH, Fedele S, et al. Osteoporosis and bisphosphonates-related osteonecrosis of the jaw: not just a sporadic coincidence–a multi-centre study. J Craniomaxillofac Surg. 2011;39(4):272-277.
- Walter C, Al-Nawas B, du Bois A, Buch L, Harter P, Grötz KA. Incidence of bisphosphonateassociated osteonecrosis of the jaws in breast cancer patients. *Cancer*. 2009;115(8):1631-1637.
- 56. Lodi G, Sardella A, Salis A, Demarosi F, Tarozzi M, Carrassi A. Tooth extraction in patients taking intravenous bisphosphonates: a preventive protocol and case series. *J Oral Maxillofac Surg.* 2010;68(1):107-110.
- Thumbigere-Math V, Tu L, Huckabay S, et al. A retrospective study evaluating frequency and risk factors of osteonecrosis of the jaw in 576 cancer patients receiving intravenous bisphosphonates. Am J Clin Oncol. 2012;35(4):386-392.
- Yarom N, Yahalom R, Shoshani Y, Hamed W, Regev E, Elad S. Osteonecrosis of the jaw induced by orally administered bisphosphonates: incidence, clinical features, predisposing factors and treatment outcome. *Osteoporos Int*. 2007;18(10):1363-1370.
- Assouline-Dayan Y, Chang C, Greenspan A, Shoenfeld Y, Gershwin ME. Pathogenesis and natural history of osteonecrosis. Semin Arthritis Rheum. 2002; 32(2):94-124.
- Chiu CT, Chiang WF, Chuang CY, Chang SW. Resolution of oral bisphosphonate and steroidrelated osteonecrosis of the jaw—a serial case analysis. J Oral Maxillofac Surg. 2010;68(5):1055-1063.

- Nisi M, La Ferla F, Karapetsa D, et al. Risk factors influencing BRONJ staging in patients receiving intravenous bisphosphonates: a multivariate analysis. *Int J Oral Maxillofac Surg.* 2015;44(5):586-591.
- Ficarra G, Beninati F, Rubino I, et al. Osteonecrosis of the jaws in periodontal patients with a history of bisphosphonates treatment. J Clin Periodontol. 2005;32(11):1123-1128.
- 63. Sharma D, Ivanovski S, Slevin M, et al. Bisphosphonate-related osteonecrosis of jaw (BRONJ): diagnostic criteria and possible pathogenic mechanisms of an unexpected anti-angiogenic side effect. Vasc Cell. 2013;5(1):1.
- Mavrokokki T, Cheng A, Stein B, Goss A. Nature and frequency of bisphosphonate-associated osteonecrosis of the jaws in Australia. J Oral Maxillofac Surg. 2007;65(3):415-423.
- 65. American Dental Association Council on Scientific Affairs. Dental management of patients receiving oral bisphosphonate therapy: expert panel recommendations. J Am Dent Assoc. 2006;137(8):1144-1150.
- 66. Patel D, Chia K, Kwok J, et al. The use of dental alert cards for 'at risk' MRONJ patients [abstract P87]. Br J Oral Maxillofac Surg. 2017;55(10):e114.
- Diniz-Freitas M, Limeres J. Prevention of medication-related osteonecrosis of the jaws secondary to tooth extractions. A systematic review. *Med Oral Patol Oral Cir Bucal*. 2016;21(2): e250-e259.
- Soundia A, Hadaya D, Esfandi N, et al. Osteonecrosis of the jaws (ONJ) in mice after extraction of teeth with periradicular disease. *Bone*. 2016;90:133-141.
- Kyrgidis A, Arora A, Lyroudia K, Antoniades K. Root canal therapy for the prevention of osteonecrosis of the jaws: an evidence-based clinical update. *Aust Endod J.* 2010;36(3): 130-133.
- Alsalleeh F. Endodontic management of nonrestorable teeth in patients at risk of developing osteonecrosis of the jaw: case series. *Saudi Endod J.* 2016;6(3):141-147.
- AlRahabi MK, Ghabbani HM. Clinical impact of bisphosphonates in root canal therapy. Saudi Med J. 2018;39(3):232-238.
- Gallego L, Junquera L, Pelaz A, Díaz-Bobes C. Rubber dam clamp trauma during endodontic treatment: a risk factor of bisphosphonate-related osteonecrosis of the jaw? J Oral Maxillofac Surg. 2011;69(6):e93-e95.
- Kyrgidis A, Arora A, Antoniades K. Rubber dam clamp trauma, root canal therapy, and osteonecrosis of the jaw [comment]. J Oral Maxillofac Surg. 2011;69(7):1854-1855; author reply 1855-1856.
- Mücke T, Deppe H, Hein J, et al. Prevention of bisphosphonate-related osteonecrosis of the jaws in patients with prostate cancer treated with zoledronic acid - a prospective study over 6 years. J Craniomaxillofac Surg. 2016;44(10):1689-1693.